

# WEEKLY SCIENCE



## **PULSATILE TINNITUS**

Prof. Adhore M. D. Department of Statistic.

#### **ABSTRACT:**

ulsatile tinnitus, dissimilar to idiopathic tinnitus, as a rule has a particular, identifiable reason. In any case, instability frequently emerges in clinical practice about the discoveries to be looked for and the system for work-up.

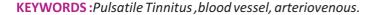



 $\label{thm:continuous} Specific\ writing\ audit\ and\ assessment\ of\ our\ own\ arrangement\ of\ patients.$ 

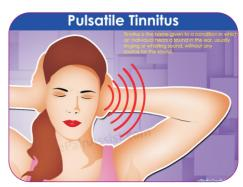

## Results

Pulsatile tinnitus can have many causes. No imminent examinations regarding this matter are accessible to date. Pulsatile tinnitus requires both a useful organ of hearing and a real, physical wellspring of sound, which can, under specific conditions, even be externalized by an inspector. Pulsatile tinnitus can be arranged by its site of era as blood vessel, arteriovenous, or venous. Run of the mill blood vessel causes are arteriosclerosis, dismemberment, and fibromuscular dysplasia. Basic causes at the arteriovenous intersection incorporate arteriovenous fistulae and exceedingly vascularized skull base tumors. Basic venous causes are intracranial hypertension and, as inclining variables, irregularities and ordinary variations of the basal veins and sinuses. In our own particular arrangement of patients, pulsatile tinnitus was frequently because of very vascularized tumors of the transient bone (16%), trailed by venous typical variations and inconsistencies (14%) and vascular stenoses (9%). Dural arteriovenous fistulae, fiery hyperemia, and intracranial hypertension were tied for fourth place (8% each).



Table 1
Frequency of causes of pulsatile tinnitus

## Types of pulsatile tinnitus

The most well-known order of tinnitus cases in the writing is subjective (heard by the patient just) versus objective (recognizable to the analyst moreover). This qualification relies upon how hard the clinician looks for the sound and does not reflect etiology. We along these lines utilize an alternate arrangement, one situated more

towards where the sound exudes from and its pathophysiology: Pulsatile tinnitus can be blood vessel or venous in beginning, or it might start amongst corridors and veins, i.e. in vessels or the arteriovenous move.

## Tinnitus arising in the arteries

#### Vascular stenoses:

Arteriosclerotic plaques and stenoses in the vessels of the head and neck are the most widely recognized reason for pulsatile tinnitus in the elderly (1). It is splendidly workable for the reason for tinnitus to prompt contralateral indications: Closure of a vessel on one side of the body may prompt a compensatory increasing speed in stream in the open vessel, which at that point ends up noticeably symptomatic as tinnitus.

Prolongations and circles in the courses that supply the mind are infrequently portrayed as a reason for pulsatile tinnitus (3). In any case, on the grounds that such discoveries are additionally normal in asymptomatic patients, especially the elderly, they should be assessed mindfully and ought not be reason for not looking painstakingly for another reason.

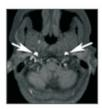

Figure 1
Bilateral carotid dissection in a 41-year-old woman.

#### **Aneurysms:**

Aneurysms of the inner carotid supply route or the vertebral conduit frequently prompt turbulent bloodflow, however it is shockingly uncommon for them to wind up noticeably clinically show as pulsatile tinnitus. Dismembering aneurysms are exemptions to this (3).

#### Anatomical variants and abnormalities of the arteries:

The uncommon ectopic interior carotid vein, carotid-cochlear dehiscence, and relentless stapedial supply route can be analyzed utilizing processed tomography (CT) (8–10). The recurrence of vascular circles in the internal ear is higher in people with pulsatile tinnitus than chance alone would foresee (11). The exchange of stream sounds to the inward ear by bone conduction might be a reason for pulsatile tinnitus (12). Tiny vascular variations from the norm in the internal ear ought to be said for culmination (13).

## Tinnitus arising in the arteriovenous transition

Arteriovenous fistulas can cause unendurably noisy pulsatile thundering sounds that can regularly be heard by the clinician as well. Numerous patients are analyzed simply after a since a long time ago, included process. Be that as it may, the genuine danger of harm postured by fistulas lies not in impede rather in the life systems of venous seepage. This decides if neurological complexities (central indications, raised intracranial weight, intracranial drain) may emerge notwithstanding tinnitus (14).

## **Case Study**

The 81-year-old female patient had been grumbling of unendurable right-sided pulsatile tinnitus for five months, prompting significant rest issue. She had counseled a few authorities yet not acquired a particular conclusion. The patient at that point endeavored suicide. MRA gave starting proof of the reason for the tinnitus



(Figure). Physical examination uncovered a pulsatile sound behind the correct ear that was noticeable on auscultation. Blood vessel pressure in the correct side of the neck and the correct mastoid process drove the clamor to stop. Catheter angiography was shown due to a suspected dural arteriovenous fistula.

Dural arteriovenous fistula, MRA indicated just inconspicuous adjustments because of atypical streams in the privilege transverse sinus (bolt). neurological intricacies (expanded intracranial

#### **PULSATILE TINNITUS**

weight, cerebral discharge, central neurological side effects), finish devastation of the fistula, which would have been asset concentrated and conceivably exceptionally unsafe, was not shown; rather, just symptomatic endovascular treatment was demonstrated, as the minimum obtrusive conceivable surgery: The fistula vessels driving from the occipital supply route were embolized utilizing polyvinyl liquor particles, under nearby anesthesia. This settled the horrendous tinnitus. Six months after treatment, the patient immediately sent a note to say thanks and announced that the tinnitus had vanished long haul.



## **Capillary hyperemia:**

Throbbing sounds in the ear that are synchronous with the heartbeat in intense otitis is anything but difficult to clear up utilizing the patient's therapeutic history and consequences of clinical examinations. In otosclerosis, arteriovenous microfistulas over the oval window prompt pulsatile tinnitus (1).

### Tinnitus arising in the veins

The bloodflow in the human body causes consistent stream sounds. These are not for the most part deliberately saw (10). They are heard just when they are loud to the point that they can never again be smothered by the hearing organs and sound-related pathway, normally as venous tinnitus. Venous murmur, regularly neglected, can be heard through a stethoscope and is believed to be caused by modified bloodflow practices, typically in frailty. The subsequent turbulences are seen as murmuring sounds.

### **Intracranial hypertension:**

Pulsatile tinnitus can be caused by an expansion in intracranial weight (24). One of the causes, especially in youthful, overweight ladies, is pseudotumor cerebri, all the more precisely portrayed as idiopathic intracranial hypertension. Manifestations are migraines and visual unsettling influence. Pulsatile tinnitus happens in 65% of patients (25). X-ray frequently uncovers discharge sella disorder, a prolapse of CSF-filled arachnoid films from the suprasellar storages through the sellar stomach and into the sella turcica. Specific care ought to be taken to recognize any stenosis of the venous sinuses. Veins can end up noticeably limited from outside because of intracranial hypertension, yet the turn around is likewise valid: An essential sinus stenosis can likewise be the reason for intracranial hypertension. Notwithstanding clinical side effects, lumbar cut with estimation of CSF weight, which imaging can't uncover, can manage conclusion. Treatment comprises of lumbar punctures to diminish CSF weight or surgical CSF seepage (ventriculoperitoneal or lumboperitoneal shunt, optic nerve sheath fenestration).

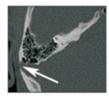

Figure 3
Diverticulum of the right transverse sinus (arrow)

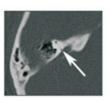

Figure 4

Dehiscence of the posterior portion of the anterior semicircular canal to the superior petrosal sinus (arrow). Clinical symptoms: right-sided pulsatile tinnitus, unpleasant perception of the patient's own footsteps

#### Anatomical variants and abnormalities of the veins and sinuses:

Atypical arrangements of the jugular globule support the advancement of venous tinnitus. These incorporate a high-riding jugular globule, a jugular knob in a surprisingly horizontal area, augmented jugular knob, and jugular globule diverticulum. In any case, there are enormous varieties amongst people, and these variations are normal, asymptomatic accidental discoveries (26–28). This is likewise valid for emissary veins (condylar or mastoid), which may be related with tinnitus but on the other hand are discovered as often as possible.

## **Examination procedures**

## Clinical

Notwithstanding questions concerning the term and reason for tinnitus and any past cerebrocranial injury, the patient's medication history is imperative, as a few substances (ACE inhibitors, calcium adversaries) support pulsatile tinnitus (24). Normally, it must be resolved whether the tinnitus is really synchronous with the heartbeat. Watchful auscultation of the head and neck locale and the heart ought to be performed in a totally calm condition with no upsetting outer sounds. Incitement and pivot moves (Table 2) can be utilized to recognize whether the tinnitus sounds are blood vessel or venous in root. Basic examinations incorporate taking circulatory strain, deciding body mass list, testing for weakness, and discounting hyperthyroidism.

#### **Acknowledgments**

Deciphered from the first German via Caroline Devitt, M.A. We might want to express gratitude toward Dipl.- Ing. O. Berboth of the IT Department at Fulda Hospital for his inquiry of therapeutic reports.

We are additionally thankful to Dr. A. Straube of the Magnetic Resonance Imaging Practice at St. Joseph's Hospital, Berlin for her consent to utilize the picture in the Case Study.

### **CONCLUSION**

The clinical discoveries and imaging contemplates should dependably be assessed together. Exhaustive history-taking and clinical examination are the reason for the productive utilization of imaging concentrates to uncover the reason for pulsatile tinnitus.

Tinnitus is the cognizant, generally undesirable view of sound that emerges or appears to emerge automatically in the ear of the influenced person. Much of the time there is no certified physical wellspring of sound. This nonpulsatile tinnitus is caused by a hearing glitch (1). Under 10% of tinnitus patients experience the ill effects of pulsatile tinnitus (2). On the off chance that tinnitus can likewise be recognized by a clinician, it is depicted as goal. Pulsatile tinnitus requires hearing, as there is normally a real physical wellspring of sound (3). Pulsatile tinnitus is along these lines included under the umbrella terms "physical tinnitus" and "somatosounds" (4). There are two conceivable reasons for pulsatile tinnitus:

- Bloodflow quickens, or changes in bloodflow disturb laminar stream, and the subsequent neighborhood turbulence is capable of being heard.
- Normal stream sounds inside the body are seen all the more strongly, either because of modifications in the internal ear with expanded bone conduction or because of unsettling influence of sound conduction prompting loss of the covering impact of outside sounds.

## **REFERENCES**

- 1. de Ridder D, Menovsky D, van de Heyning P. An otoneurosurgical approach to non-pulsatile and pulsatile tinnitus. B-ENT. 2007;3(Suppl 7):79–86. [PubMed]
- 2. Kircher ML, Standring RT, Leonetti JP. Neuroradiologic assessment of pulsatile tinnitus. Otolaryngol Head Neck Surg. 2008;139(Suppl)
- 3. Sismanis A. Pulsatile tinnitus. Otolaryngol Clin N Am. 2003;36:389–402. [PubMed]
- 4. Herraiz C, Aparicio JM. Diagnostic clues in pulsatile tinnitus. Acta Otorrinolaringol Esp. 2007;58:426–433.

## **PULSATILE TINNITUS**

[PubMed]

5. Levine RA, Nam EC, Melcher J. Somatosensory pulsatile tinnitus syndrome: Somatic testing identifies a pulsatile tinnitus subtype that implicates the somatosensory system. Trends Amplif. 2008;12:242–253.[PMC free article] [PubMed]